# **ORIGINAL ARTICLE**

# The Incidence and Risk Factors for the Presence of Type 1B or Type 3 Utero-ovarian Anastomoses During Uterine Artery Embolization

# Uterin Arter Embolizasyonu Sırasında Tip 1B veya Tip 3 Utero-ovaryan Anastomoz Varlığının Sıklığı ve Risk Faktörleri

1Ferdi Çay ២, 1Gonca Eldem ២, 2Barbaros Erhan Çil ២, 1Bora Peynircioğlu 匝

'Hacettepe University School of Medicine, Department of Radiology, Ankara-Turkey.

<sup>2</sup>Koc University School of Medicine. Department of Radiology, Istanbul-Turkey

#### Correspondence

Ferdi Çay, Medical Doctor Institution/ Department: Hacettepe University School of Medicine, Department of Radiology, Ankara-Turkey

E-Mail: drferdicay@gmail.com

#### How to cite ?

Çay F, Eldem FG, Çil BE, Peynircioğlu B. The Incidence and Risk Factors for the Presence of Type 1B or Type 3 Uteroovarian Anastomoses During Uterine Artery Embolization. Genel Tip Derg. 2024;34(1):100-103.

#### ABSTRACT

Background/Aims: Demonstration of possible utero-ovarian anastomoses (UOA) before or during

**Background/Aims:** Demonstration of possible utero-ovarian anastomoses (UOA) before or during uterine artery embolization (UAE) is important to preserve ovarian reserve. This study aimed to evaluate the incidence and risk factors for the presence of type 1b or type 3 UOA in patients undergoing UAE for the treatment of uterine myomas. **Methods:** Procedural angiographies of patients who underwent UAE were evaluated in a single academic center. Patients' demographics, indication for UAE, presence and type of UOA, presence of adnexal pathology at preprocedural MRI, history of pelvic surgery, and total uterine volume at preprocedural MRI were retrospectively evaluated. Analysis of the aforementioned variables between patients with and without UOA was performed. **Results:** This study included 30 patients with a mean age of 41.97±5.72 years (range 32 - 56). UOA was found in 17 (56.6%) patients, 10 (33.3%) of them were type 1b, and 7 (23.3%) of them were type 3. Five patients (17.2%) had adnexal pathology at pre-procedural MRI and 2 patients (40%) had a history of pelvic surgery. The mean total uterine volume was 607.1 cm3. In the analysis of variables between patients with and without UOA, UOA presence was significantly higher in patients with a history of pelvic surgery (p=0.005). All of the patients with a history of myomectomy were found to have type 1 b or type 3 UOA. No significant relation between UOA and age, the presence of adnexal pathology, and uterine volume were detected. **Conclusion:** Utero-ovarian anastomoses are commonly encountered during UAE. A history of pelvic surgery was found to be a risk factor for the presence of type 1 b and type 3 UOA.

Keywords: Uterine artery embolization, Utero-ovarian anastomoses, Arterial angiography, Pelvic surgery, Ovarian reserve, Risk factors, Premature menopause

#### ÖZ

Giriş/Amaç: Uterin arter embolizasyonu (UAE) öncesinde veya sırasında olası utero-ovaryan anstomozların (UOA) gösterilmesi over rezervinin korunması açısından önemlidir. Bu çalışma, uterus miyomu tedavisi için UAE uygulanan hastalarda tip 1b veya tip 3 UOA varlığına ilişkin insidansı ve risk faktörlerini değerlendirmeyi amaçlamıştır. Yöntem: UAE yapılan hastaların işlem anjiyografileri tek akademik merkezde değerlendirildi

raktörlerini değerlendirmeyi amaçlamıştır.
Yöntem: UAE yapılan hastaların işlem anjiyografileri tek akademik merkezde değerlendirildi.
Hastaların demografik özellikleri, UAE endikasyonu, UOA varlığı ve tipi, işlem öncesi MRG'de adneksiyal patoloji varlığı, pelvik cerrahi öyküsü ve işlem öncesi MRG'de toplam uterus hacmi retrospektif dosya incelemesi ile değerlendirildi. Yukarıda belirtilen değişkenlerin UOA'sı olan ve olmayan hastalar arasında analizi yapıldı.
Bulgular: Bu çalışmaya yaş ortalaması 41.97±5.72 yıl (32 – 56 yıl arası) olan 30 hasta dahil edildi.
Hastaların 17'sinde (%56.6) UOA saptandı, bunların 10'u (%33.3) tip 1b, 7'si (%23.3) tip 3 idi. İşlem öncesi MRG'de 5 hastada (%17.2) adneksiyal patoloji varlığı UOA overliği anlamlı derecede yüksekti (p=0.005). Miyomektomi öyküsü olan hastaların tamamında tip 1b veya tip 3 UOA mevcuttu. UOA ile yaş, adneksiyal patoloji varlığı ve uterus hacmi arasında anlamlı bir ilişki saptanmadı. saptanmadı

Sonuç: Utero-ovaryan anastomozlara UAE sırasında sıklıkla rastlanır. Bu çalışmada pelvik cerrahi öyküsü tip 1b ve tip 3 UOA varlığı için bir risk faktörü olarak bulunmuştur.

Anahtar Kelimeler: Uterin arter embolizasyonu, utero-ovaryan anastomozlar, arteriyel anjiyografi, pelvik cerrahi, over rezervi, risk faktörleri, erken menopoz

## Introduction

is an effective technique in the management of (FSH). Razavi, et al. (7) established an angiographic

The most common solid pelvic tumor in females is symptomatic uterine myomas (3). The impact of the uterine myomas. Uterine myomas affect up to 68.6% UAE on the ovarian reserve is still subject to debate. of women, and 25-50% of patients with myomas are Although a recent meta-analysis (4) has shown that UAE symptomatic (1). Uterine myomas can cause pelvic does not seem to affect ovarian reserve as measured pain, abnormal uterine bleeding (AUB), reproductive by serum concentrations of anti-mullerian hormone dysfunction such as infertility, miscarriage, obstetric (AMH) and follicle-stimulating hormone (FSH), Sheikh, complications, and symptoms related to the mass et al. (5) and Kim, et al. (6) reported that UAE might effect such as constipation, urinary frequency, and have an impact on ovarian reserve as measured by hydronephrosis (2). Uterine artery embolization (UAE) serum concentrations of follicle-stimulating hormone



classification for utero-ovarian anastomoses (UOA) including 4 types (type 1a, type 1b, type 2, type 3). The characteristics of each type of UOA are listed in Table 1. Type 1b or type 3 have been found to be risk factors for non-target ovarian embolization during the UAE and for premature menopause after the UAE (5,7).

As type 1b or type 3 UAOs may have an effect on ovarian reserve, it is important to know the incidence and predictors of these UOA in the management of patients with myomas. Tubo-ovarian pathology, history of pelvic surgery, and large fundal myomas have been determined to be risk factors for ovarian arterial supply to uterine myomas (8). According to the classification of Ravazi et al., ovarian arterial supply to uterine myomas is consistent with type 1 and type 2 UOA, and these risk factors are valid for this type of UOA. There is no clear data in the literature for risk factors of type 1b and type 3 UOA. In patients with a high probability for type 1b or type 3 UAO, operators should look for them as they can be manageable with coil embolization or particle up-sizing (3,5). The aim of this study was to evaluate the incidence and risk factors of type 1b or type 3 UOA in a single tertiary center experience.

## **Materials and Methods**

Institutional ethics board approval was obtained for this retrospective study. Written informed consent was obtained from all patients before the procedure. Angiographic examinations of patients who underwent UAE for symptomatic myomas ± adenomyosis were retrospectively evaluated in a single tertiary center between January 2015 and December 2022. Patients who underwent UAE for uterine arteriovenous malformation or obstetric disorders were not included in the study. Patients' age, the indication for UAE, the presence and type of UOA, the presence of adnexal pathology at preprocedural MRI, history of pelvic surgery, and total uterine volume at preprocedural MRI were evaluated. The ovarian cyst without a solid component was considered pathological if it was larger than 3 cm in size (9). Volume calculation was performed using the formula of a prolate ellipse (length × depth × width × 0.5233). Type 1b or type 3 UOA were evaluated from angiographic images that were obtained after selective catheterization of each uterine artery with a contrast injection rate of 3cc/s for 4 s. Internal iliac arteries catheterization was performed with 4 F cobra and/or SIM 1 diagnostic catheter and selective uterine artery catheterization was performed with 2.4 F microcatheter. The microcatheter was advanced inside the uterine artery until no further catheter advancement was possible due to the tortuosity of the artery. Examples of type 1b and type 3 UOA are shown in Figure 1 and 2, respectively.

For statistical analysis, SPSS 23.0 (IBM Corp, Armonk, NY, USA) was used. Categorical data were presented as percentages and continuous data were presented as mean ± Standard Deviation. Categorical variables were compared with the Chi-square test or the Fisher exact test based on the number of variables. A

comparison of the mean of the continuous variable was performed with the independent t-test. Statistical significance was set to p<0.05.

# Results

This study included 30 patients who underwent UAE with a mean age of 41.97±5.72 years (range 32 - 56). The indications for UAEs were AUB in 19 (63.3%), mass effect in 4 (13.3%), pelvic pain in 1 (3.3%), infertility in 1 (3.3%), and a combination of them in 5 (16.7%)patients. In addition to uterine myomas, 3 patients had adenomyosis. UOA was identified in 17 (56.6%) patients' angiographies, 10 (33.3%) of them were type 1b and 7 (23.3%) were type 3. In two patients UOA was bilateral, one patient for each type. Therefore, the rate of bilateral UOA was 11.7% (2 of 17 patients with UOA). All patients except one had a pre-procedural MRI examination. Five (17.2%) patients had adnexal pathology at pre-procedural MRI which were ovarian cysts larger than 3 cm in 3, endometrioma in 1, and hydrosalpinx in 1 patient. Twelve (40%) patients had a history of pelvic surgery; 7 patients had myomectomy, 3 patients had C-Section, 1 patient had cystectomy and 1 patient had surgery for ectopic pregnancy. The mean total uterine volume was 607.1 cm3. Univariate analysis of variables between patients with and without UAO are listed in Table 2. Age, the presence of adnexal pathology, and uterine volume were not significantly related to UOA. A history of pelvic surgery was significantly related to UOA (p=0.005). In this study, all of the patients with a history of myomectomy (n=7) had type 1b or type 3 UOA.

 Table 1: Types of uterio-ovarian anastomoses according to Razavi, et al.'s classification (7)

Type 1a	The ovarian artery connects to the intramural uterine artery before the myoma supply through the tubo-ovarian segment. The flow in the tubal artery was toward the uterus, without evidence of retrograde reflux in the direction of the ovary on selective uterine angiograms.
Type 1b	The ovarian artery supplied the myomas in a similar manner as that of type Ia. However, reflux into the ovarian artery was seen on the pre-embolization selective uterine angiogram with washout of contrast material toward the uterus at sequential angiographic images.
Type 2	The ovarian artery supplies the myoma directly, without prior con- nection to the uterine artery.
Type 3	The ovarian supply is at least in part from the uterine artery, with flow in the tubo-ovarian seament toward the ovary.

 Table 2: Analysis of Variable Between Patients with and without Type

 1b or Type 3 UOA

Type 1b or Type 3 UOA Present (n=17)	Type 1b or Type 3 UOA Absent (n=13)	p value
41.41±5.3	42.69±.639	0.56
4 (23.5)	1 (8.3)	0.37
11 (64.7)	1 (7.7)	0.005
584.1±380.9	640.7±410.5	0.72
	Type 3 UOA Present (n=17) 41.41±5.3 4 (23.5) 11 (64.7)	Type 3 UOA         3 UOA Absent           Present (n=17)         (n=13)           41.41±5.3         42.69±.639           4 (23.5)         1 (8.3)           11 (64.7)         1 (7.7)

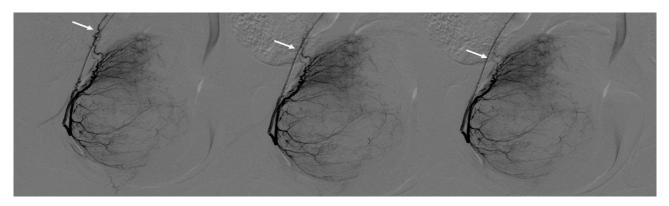

Fig. 1 Example of type 1b utero-ovarian anastomosis. Selective uterine angiography shows reflux of the contrast medium to the ovarian artery and wash-out of the contrast medium towards to the uterus during injection (left to right arrows).

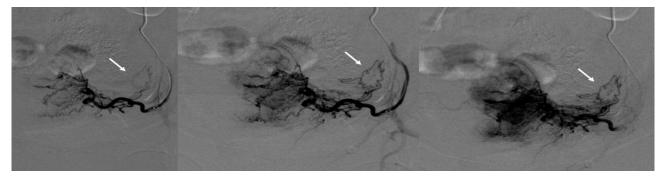

Fig. 2 Example of type 3 utero-ovarian anastomosis. Selective uterine angiography shows contrast filling of the ovarian artery from the uterine artery. Flow was towards the ovary throughout the injection (left to right arrows).

### Discussion

Although the effectiveness of UAE in symptomatic myomas has been shown in multiple studies, its impact on ovarian reserve and reproduction is a matter of debate (10-12). Reported risk factors for premature menopause after UAE are >45 age and certain UOA types such as type 1b and type 3 (5,7). Type 1a and type 2 UOA were reported as risk factors for symptom recurrence and reintervention after UAE (13,14). The impact of UOA on treatment outcomes is fairly studied in the literature. However, the risk factors for the development of UOA are not well studied. This study is one of the first studies that evaluate risk factors for type 1b or type 3 UOA. It is important to define the high-risk patients for the presence of UOA before the UAE procedure, as UOA may be obscured by uterine blush, and additional images with different projections may be needed for the detection of UOA. Also, patients with risky UOA for ovarian failure may require specific precautions to prevent ovarian embolization such as use of larger particles or coil embolization of anastomosis (3,5). In this study, a history of pelvic surgery was significantly related to presence of type 1b or type 3 UAO and all of the patients with a history of myomectomy had type 1b or type 3 UAO. Therefore, when performing UAE in patients with a history of pelvic surgery, special attention should be given to detect UOA. Flow dynamic changes in the pelvic vasculature after pelvic surgery have been demonstrated in the literature (15-17). These changes may be held accountable for the increased presence of type 1b and type 3 UOA in patients with a history of pelvic surgery in this study. Razavi, et al. suggest evaluation of ovarian abnormality in patients with type 3 UOA (7); however, there was no relation between the presence of adnexal pathology at preprocedural MRI and type 3 UOA in this study.

Although UOA was found in all cases that were assessed anatomically (18,19), UOA's angiographic prevalence was reported to be in the range of 32.2 to 97% (5-7, 14, 20). The UOA rate in this study was 56.6%, which was within the range of reported UOA in the literature. Angiographic detection of UOA has its importance as it correlates with the particle reaching the ovary (21). Kim, et al. reported that in patients who underwent hystero-oophorectomy after UAE, particles were not present in the ovary of patients without utero-ovarian anastomosis at angiography (21). One of the issues with the angiographic detection of UOA is absence of a standardized protocol for angiographic image acquisition. Contrast injection rate, duration, catheter size used for contrast injection, catheter position within the uterine artery, and degree of tube rotation while obtaining angiographic images may vary between operators or institutions. This may be the reason for such a wide range of reported prevalence of angiographic UOA. Other limitations of this study were the retrospective data collection and the relatively small number of patients. As this study represents experience from a single center, its generalizability is limited.

In conclusion, utero-ovarian anastomoses are common findings during UAE. The history of pelvic surgery was a risk factor for type 1b and type 3 UOA during UAE in this study. Special attention should be given to the detection of type 1b and type 3 UOA in patients with a history of pelvic surgery. Acquiring additional images with different projections should be considered in these patients as UOA can be obscured by uterine blush.

**Conflicts of interest:** All authors declare that there is no conflict of interest in this study.

**Informed consent:** Ethics committee approval was obtained from the institution for the study and written consent was obtained from all patients before the procedures.

**Funding:** This research received no specific grant from any funding agency in the public, commercial, or not-for-profit sectors.

#### **Author Contributions**

Conception: F.Ç., Design: F.Ç., B.Ç., B.P., Supervision: F.Ç., B.P., Data Collection and Processing: F.Ç., G.E., Analysis and Interpretation: F.Ç., G.E., B.Ç., B.P. Literature Review: F.Ç., G.E., Writer: F.Ç., B.Ç., Critical Review: F.Ç., G.E., B.Ç., B.P.

### References

1.Marsh EE, Al-Hendy A, Kappus D, Galitsky A, Stewart EA, Kerolous M. Burden, Prevalence, and Treatment of Uterine Fibroids: A Survey of U.S. Women. J Womens Health (Larchmt). 2018; 27(11): 1359-1367.

2.Wallach EE, Vlahos NF. Uterine myomas: an overview of development, clinical features, and management. Obstet Gynecol. 2004; 104(2): 393-406.

3.Stewart JK. Uterine artery embolization for uterine fibroids: a closer look at misperceptions and challenges. Tech Vasc Interv Radiol. 2021; 24(1): 100725.

4.El Shamy T, Amer SAK, Mohamed AA, James C, Jayaprakasan K. The impact of uterine artery embolization on ovarian reserve: A systematic review and meta-analysis. Acta Obstet Gynecol Scand. 2020; 99(1): 16-23.

5.Sheikh GT, Najafi A, Cunier M, Hess TH, Binkert CA. Angiographic detection of utero-ovarian anastomosis and influence on ovarian function after uterine artery embolization. Cardiovasc Intervent Radiol. 2020; 43(2): 231-237.

6.Kim HS, Tsai J, Lee JM, Vang R, Griffith JG, Wallach EE. Effects of utero-ovarian anastomoses on basal follicle-stimulating hormone level change after uterine artery embolization with tris-acryl gelatin microspheres. J Vasc Interv Radiol. 2006; 17(6): 965-971.

7.Razavi MK, Wolanske KA, Hwang GL, Sze DY, Kee ST, Dake MD. Angiographic classification of ovarian artery-to-uterine artery anastomoses: initial observations in uterine fibroid embolization. Radiology. 2002; 224(3): 707-712.

8.Pelage JP, Walker WJ, Le Dref O, Rymer R. Ovarian artery: angiographic appearance, embolization and relevance to uterine fibroid embolization. Cardiovasc Intervent Radiol. 2003; 26(3): 227-233.

9.Langer JE, Oliver ER, Lev-Toaff AS, Coleman BG. Imaging of the female pelvis through the life cycle. Radiographics. 2012; 32(6): 1575-1597.

10.Gupta JK, Sinha A, Lumsden MA, Hickey M. Uterine artery embolization for symptomatic uterine fibroids. Cochrane Database of Syst Rev. 2014; 12: CD005073

11.de Bruijn AM, Ankum WM, Reekers JA, Birnie E, van der Kooij SM,

Volkers NA, et al. Uterine artery embolization vs hysterectomy in the treatment of symptomatic uterine fibroids: 10-year outcomes from the randomized EMMY trial. Am J Obstet Gynecol. 2016; 215(6): 745. e1-12.

12.Mara M, Maskova J, Fucikova Z, Kuzel D, Belsan T, Sosna O. Midterm clinical and first reproductive results of a randomized controlled trial comparing uterine fibroid embolization and myomectomy. Cardiovasc Intervent Radiol. 2008; 31: 73-85.

13.Salazar GM, Walker TG, Conway RF, Yeddula K, Wicky S, Waltman AC, et al. Embolization of angiographically visible type I and II uteroovarian anastomoses during uterine artery embolization for fibroid tumors: impact on symptom recurrence and permanent amenorrhea. J Vasc Interv Radiol. 2013; 24(9): 1347-1352.

14.Kim HS, Tsai J, Patra A, Lee JM, Griffith JG, Wallach EE. Effects of utero-ovarian anastomoses on clinical outcomes and repeat intervention rates after uterine artery embolization. J Vasc Interv Radiol. 2006; 17(5): 783-789.

15.Xiangying H, Lili H, Yifu S. The effect of hysterectomy on ovarian blood supply and endocrine function. Climacteric. 2006; 9(4): 283-289.

16.Nahás EAP, Pontes A, Nahas-Neto J, Borges VTM, Dias R, Traiman P. Effect of total abdominal hysterectomy on ovarian blood supply in women of reproductive age. J Ultrasound Med. 2005; 24(2): 169-174.

17. Mahesan A, Sadek S, Sabouni R, Stadtmauer L. Utero-ovarian arterial blood flow is impaired at 1 month follow-up after roboticassisted laparoscopic myomectomy. Fertil Steril. 2018; 110(4): e134.

18.Kozik W. Arterial vasculature of ovaries in women of various ages in light of anatomic, radiologic and microangiographic examinations. Ann Acad Med Stetin. 2000; 46: 25-34.

19.Ouyang Z, Liu P, Yu Y, Chen C, Song X, Liang B, et al. Role of ovarian artery-to-uterine artery anastomoses in uterine artery embolization: initial anatomic and radiologic studies. Surg Radiol Anat. 2012; 34: 737-741.

20.Lanciego C, Diaz-Plaza I, Ciampi J-J, Cuena-Boy R, Rodríguez-Martín N, Maldonado M-D, et al. Utero-ovarian anastomoses and their influence on uterine fibroid embolization. J Vasc Interv Radiol. 2012; 23(5): 595-601.

21.Kim HS, Thonse VR, Judson K, Vang R. Utero-ovarian anastomosis: histopathologic correlation after uterine artery embolization with or without ovarian artery embolization. J Vasc Interv Radiol. 2007; 18(1): 31-39.