Received: 19-09-2022 | Accepted: 17-10-2022

DOI: 10.54005/geneltip.1177492

CASE REPORT

Concomitant Heart Surgery with Pulmonary Hamartoma Resection: A Case Report

Eş Zamanlı Kalp Cerrahisi ve Pulmoner Hamartom Rezeksiyonu: Olgu Sunumu

¹Atilla Orhan (D), ²Ömer Tanyeli (D), ²Niyazi Görmüş (D)

¹Selcuk University, Faculty of Medicine, Dept. of Cardiovascular Surgery ²Necmettin Erbakan University, Faculty of Medicine, Dept. of Cardiovascular

Correspondence

Atilla Orhan, Selcuk University, Faculty of Medicine, Depth. Of Cardiovascular Surgery, Selçuklu, Konya / Türkiye

E-Mail: atillaorhan@amail.com

How to cite?

Orhan A., Tanveli Ö., Görmüs N. Concomitant Heart Surgery With Pulmonary Hamartoma Resection. Genel Tip Dergisi. 2022; 32(5): 624-626

ABSTRACT

Concomitant lesions of the heart and lung are rare, but when present, they pose a therapeutic challenge to surgeons. A combined procedure clears the need for a second major procedure, improving outcomes and providing economic benefits. However, cardiopulmonary bypass may adversely affect the natural history of pulmonary masses when malignancy is suspected. To avoid these suspects, off-pump techniques may be preferred in suitable patients.

This article presents a case of simultaneous off-pump coronary artery bypass grafting and pulmonary hamartoma resection in a 53-year-old man who detectéd a lung mass during préoperativé preparation.

Keywords: coronary artery bypass grafting, hamartoma, off-pump

Kalp ve akciğerin eşlik eden lezyonları nadirdir, ancak mevcut olduklarında cerrahlar için reapötik bir zorluk oluşturular. Kombine bir prosedür, sonuçlan iyileştirerek ve ekonomik faydalar sağlayarak ikinci bir ana prosedüre olan ihtiyacı ortadan kaldırır. Ancak kardiyopulmoner baypas, maligniteden şüphelenildiğinde pulmoner kitlelerin doğal seyrini olumsuz etkileyebilir. Bu şüphelerin önüne geçmek için uygun hastalarda off-pump teknikler tercih edilebilir.
Bu makalede preoperatif hazırlık sırasında akciğerde kitle tespit edilen 53 yaşındaki erkekte eş zamanlı off-pump koroner arter baypas greftleme ve pulmoner hamartom rezeksiyonu yaptığımız bir olguyu sunuyoruz.

Anahtar Kelimeler: hamartom, koroner baypas, off-pump

Introduction

factor is the concern that an open-heart operation to suitable in such cases (1, 2). be performed at the first stage in a staged procedure five decades (3, 4).

Before planned cardiac surgery, pulmonary masses Case Report are rarely recognized and pose a therapeutic for surgeons (1, 5).peribronchial mesenchyme (1, 2, 7, 8).

Heart surgeries can be performed with (on-pump) of chronic obstructive pulmonary disease.

Patients who require both open heart surgery and or without (off-pump) cardiopulmonary bypass (CPB). lung resection because of a suspected lung mass and The on-pump technique is a standard technique. The heart disease are a matter of debate among surgeons off-pump technique is well-known and widely used (1). However, most surgeons prefer simultaneous in coronary revascularization, especially in patients intervention due to acceptable results and low-cost with low ejection fraction and severe left ventricular (2). Among the factors forcing them to attempt a dysfunction (1, 2, 9). In patients requiring both lung simultaneous intervention is a belief that the surgeons resection and coronary revascularization, surgeons cannot afford two separate procedures due to the are concerned that CPB may cause mass metastasis. patient's advanced age and frailty (1, 2). Another Therefore, the off-pump technique is preferred when

will cause the spread of possible lung malignancy (2). This report aims to present our experience with Nevertheless, simultaneous cardiac revascularization concomitant off-pump coronary revascularization and and lung resections have been performed safely for pulmonary chondromatous hamartoma resection and discuss its benefit and safety.

Pulmonary A 53-year-old man, diabetic and hypertensive for eight chondromatous hamartomas are the most common years, was admitted with unstable angina to the hospital. benign lung tumors. These hamartomas account for He had a 35-pack-year smoking history, had a history of 8% of all pulmonary neoplasms (6). These neoplasms an acute cerebrovascular accident a year ago, and his are developmental malformations arising from the brother had died of myocardial infarction. On physical examination, the cardiovascular system examination was normal; however, there were signs and symptoms



Electrocardiography revealed subacute posteroinferior myocardial infarction. The x-ray revealed a well-circumscribed lesion in the left lung. A computerized chest tomography confirmed this finding (Figure 1). Coronary angiography showed three-vessel disease with severe left ventricular dysfunction.

We preferred off-pump coronary artery revascularization and simultaneous left lung mass resection technique because the patient had threevessel disease with low left ventricle ejection fraction, lung mass, decreased respiratory function, and a history of cerebrovascular accident. In operation, firstly, the left internal mammary artery was harvested after median sternotomy. Secondly, a well-circumscribed mass of 3x3x2 cm was completely resected before systemic heparinization (Figure 2a). Finally, offpump three-vessel coronary revascularization was performed. No postoperative complications were observed, and the patient was discharged on the sixth postoperative day.

The histopathology was pulmonary chondromatous hamartoma. Microscopically, the tumor tissue contained crypts of mature cartilage and clefts surrounded by respiratory epithelium. There was no sign of malignancy (Figure 2b).

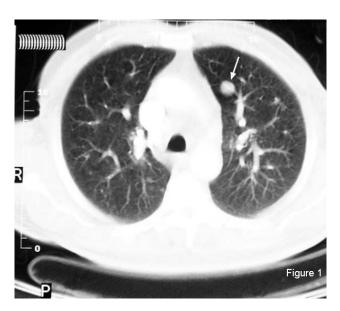

Figure 1: Computerized chest tomography showing a well-circumscribed mass at the superior segment of the lingula (white arrow).

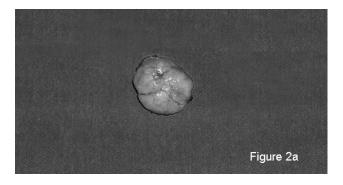

Figure 2a: Macroscopic view of the resected mass.

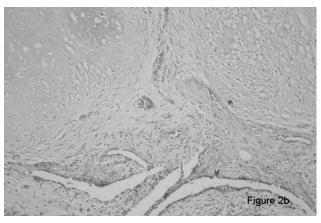

Figure 2b: Histopathological view showing mature cartilage islands and clefts surrounded by normal respiratory epithelium. These findings were regarded as the diagnosis of hamartoma under the light microscope (x10, hematoxylin-eosine-staining).

Discussion

Co-morbidities of the heart and lungs that require surgery are rare. However, most of these patients demonstrate cardiac complaints. Lung lesions are detected incidentally during preoperative examinations, as in our case (1, 2). While some surgeons prefer stepwise procedures in these patients, others prefer concomitant surgical intervention (1, 2). In coronary revascularization, surgeons use both on-pump and off-pump techniques. Considering the results, such as postoperative morbidity, mortality, and long-term survival, it is evident that the treatment option should be specific to the patient and the disease. Both techniques have advantages and disadvantages.

In on-pump coronary revascularization, patients are at risk of bleeding, which is an important cause of postoperative morbidity. In addition, the on-pump technique has disadvantages such as the potential to affect immunity, the concern of spreading the tumor, and shortening long-term survival. Most surgeons believe performing tumor resection before CPB will yield better results (1, 2, 10, 11). For these reasons, offpump revascularization is preferred in appropriate cases. We chose this technique in our case because of its convenience. In addition, because off-pump revascularization is a technique that significantly

reduces the postoperative bleeding and needs for transfusion, it also protects the patient from the side effects of CPB, such as pulmonary dysfunction (1, 9).

Median sternotomy is the preferred approach in simultaneous heart and lung surgery. The exception to this technique is the left lower pulmonary lobectomy. Median sternotomy causes fewer complications than other techniques, and pulmonary functions are better tolerated in the postoperative period (1, 2, 10, 11).

We resected the left lung mass before systemic heparin was administered. We believe removing the lung mass and controlling bleeding before heparinization will reduce complications. Most surgeons prefer systemic heparinization after mass resection (2, 12).

Some surgeons argue against concomitant surgery. Instead, they advocate the step-by-step procedure (1, 2). The reason for their preference is the patient's age and general condition, size and location of the tumor, cardiac surgery strategy, and malignant or benign nature of the tumor (1, 2, 8). Therefore, this debate among surgeons continues. Unfortunately, there are few studies on both concomitant and step-by-step surgery. Furthermore, due to the lack of controlled randomized studies, there is no consensus yet on which method should be preferred (13, 14).

In our case, histopathological findings showed benign pulmonary chondromatous hamartoma. Pulmonary hamartomas are well-circumscribed and benign masses in the lung parenchyma. Most of these tumors are of parenchymal origin (15).

They are often detected incidentally by computerized chest tomography performed in patients presenting with cardiac complaints. We believe that simultaneous surgical intervention can generally be preferred in these patients due to the difficulty of performing a preoperative biopsy in patients requiring open heart surgery. In addition, surgical resection remains the gold standard in diagnosis and treatment, as a needle-aspiration biopsy of a patient with suspected pulmonary hamartoma rarely yields diagnostic findings (2, 7).

Conclusion

Based on our experience in our case and the limited number of studies in the literature, we think that the concomitant surgical approach in treating patients with coronary revascularization and suspected lung mass is safe and carries a low risk of morbidity and mortality. However, the chosen treatment method should still be patient-specific due to the lack of controlled randomized studies.

Funding

The authors have no affiliation with any organization with a direct or indirect financial interest in the subject matter discussed in the manuscript.

Conflict of Interest

The authors have no conflict of interest.

References

1.Zhang R, Wiegmann B, Fischer S, et al. Simultaneous cardiac and lung surgery for incidental solitary pulmonary nodule: learning from the past. The Thoracic and cardiovascular surgeon 2012;60(02):150-5.

2.Šantavý P, Szkorupa M, Bohanes T, Lonský V. Simultaneous cardiac surgery with pulmonary resection. Cor et Vasa 2015;57(2):e82-e5.

3.Dalton Jr ML, Parker TM, Mistrot JJ, Bricker DL. Concomitant coronary artery bypass and major noncardiac surgery. The Journal of Thoracic and Cardiovascular Surgery 1978;75(4):621-4.

4.Girardet R, Masri Z, Lansing A. Pulmonary lesions in patients undergoing open heart surgery: approach and management. The Journal of the Kentucky Medical Association 1981;79(10):645-8.

5. Johnson JA, Landreneau RJ, Boley TM, et al. Should pulmonary lesions be resected at the time of open heart surgery? The American surgeon 1996;62(4):300-3.

6.Haberal MA, Dikis OS, Erkan A. Pulmonary hamartoma: Retrospective analysis of 24 cases. Dicle Tip Dergisi 2019;46(1):27-32.

7.Bini A, Grazia M, Petrella F, Chittolini M. Multiple chondromatous hamartomas of the lung. Interactive Cardiovascular and Thoracic Surgery 2002;1(2):78-80.

8.Alqahtani YA, Fallatah RZ, Alnaimi M. Incidental Benign Giant Pulmonary Chondroid Hamartoma. Journal of Oncology Research Reviews & Reports SRC/JONRR-150 DOI: https://doi.org/1047363/JONRR/2021 (2) 2021;146:2-3.

9.Ueki C, Miyata H, Motomura N, et al. Off-pump versus on-pump coronary artery bypass grafting in patients with left ventricular dysfunction. The Journal of thoracic and cardiovascular surgery 2016;151(4):1092-8.

10.Knaepen P, Van Swieten H, Vanderschueren R, Ernst J, Van den Bosch J. Concomitant open heart surgery and pulmonary resection for lung cancer. European journal of cardio-thoracic surgery: official journal of the European Association for Cardio-thoracic Surgery 1995;9(6):310-3; discussion 3.

11.Rao V, Todd TR, Weisel RD, et al. Results of combined pulmonary resection and cardiac operation. The Annals of thoracic surgery 1996;62(2):342-7.

12.Atılgan K, Demirdaş E, Metin B, Er ZC, Çiçekçioğlu F. A simultaneous coronary artery bypass grafting on beating heart and right upper lobectomy in a patient with a lung adenocarcinoma. Turkish Journal of Thoracic and Cardiovascular Surgery 2018;26(4):646.

13.Tourmousoglou CE, Apostolakis E, Dougenis D. Simultaneous occurrence of coronary artery disease and lung cancer: what is the best surgical treatment strategy? Interactive cardiovascular and thoracic surgery 2014;19(4):673-81.

14.Habal P, Simek J, Lonsky V, Novotny J. Possibilities of combined surgical treatment of lung tumours and heart diseases. ACTA MEDICA-HRADEC KRALOVE- 2006;49(3):175.

15. Minami Y, lijima T, Yamamoto T, et al. Diffuse pulmonary hamartoma: a case report. Pathology-Research and Practice 2005;200(11-12):813-6.